



Nonsurgical treatment of stylohyoid (Eagle) syndrome: a case report

Arman Taheri, Shahram Firouzi-Marani, Masoud Khoshbin

Department of Anesthesiology and Pain Management, Amir Alam Hospital, Tehran University of Medical Science, Tehran, Iran

Abstract (J Korean Assoc Oral Maxillofac Surg 2014;40:246-249)

Eagle syndrome is a rare condition caused by elongation of the styloid process or calcification of the stylohyoid ligament. Patients with Eagle syndrome typically present with dysphagia, dysphonia, cough, voice changes, otalgia, sore throat, facial pain, foreign body sensation, headache, vertigo, and neck pain. Here we report a case in which the patient initially presented with sore throat, left-sided facial pain, and cough. This case report provides a brief review of the diagnosis and nonsurgical management of this rare syndrome.

Key words: Eagle syndrome, Dysphonia, Heterotopic ossification, Temporal bone

[paper submitted 2014. 9. 18 / accepted 2014. 9. 19]

I. Introduction

Eagle syndrome is a rare clinical condition caused by elongation of the styloid process or by mineralization (ossification or calcification) of the stylohyoid ligament¹. The length of the styloid process is normally 2 to 2.5 cm, and elongation beyond 2.5 cm causes Eagle syndrome, which was first defined in 1937^{2,3}.

This syndrome has two types, including classic and styloid-carotid syndromes. The classic syndrome, also known as stylalgia, is usually characterized by pharyngeal pain localized to the tonsillar fossa, referred otalgia, and neck pain. It also may be associated with dysphagia, hypersalivation, sensation of a foreign body in the throat, and transient voice changes that are often seen following tonsillectomy⁴. Styloid-carotid syndrome is characterized by nonspecific symptoms caused by compression of the carotid arteries and sympathetic fibers by the styloid process⁴. The most common etiology of this syndrome is ossification or calcification of the stylohyoid ligament.

The prevalence of styloid process elongation or stylohyoid ligament mineralization in imaging studies has been reported to be between 19.4% to 52.1% in the general population⁵⁻⁷, and in up to 76% of patients with temporomandibular disorder⁸. However, the incidence of Eagle syndrome in the general population is underestimated since only 6% of those with an elongated styloid process have symptoms⁹.

Here, we present a case of Eagle syndrome treated with medical therapy.

II. Case Report

A 53-year-old woman was referred to the pain clinic at Amir Alam Hospital with a complaint of pain in the throat and the left side of the head and face. Her pain began 16 years prior following a root canal of a mandibular tooth on the left side. She at times experienced severe pain attacks lasting approximately 10 minutes with a frequency of 10 times per day, which extended from the external auditory canal to the left side of the throat. Additionally, cough was a trigger for these pain attacks. Certain odors or nervousness were also aggravating factors of her pain, while pressure on the ear and diphenhydramine were mitigating factors. The patient reported her highest and lowest pain intensity as 4 and 2, respectively, according to the numeric rating scale (NRS). The patient had a past medical history significant for hypertension and favism.

The patient's general health as well as her head and neck

Arman Taheri

Department of Anesthesiology and Pain Management, Amir Alam Hospital, North Sadi, Tehran 13185-1678, Iran

TELEFAX: +98-21-66423101

E-mail: taheria@sina.tums.ac.ir

© This is an open-access article distributed under the terms of the Creative Commons Attribution Non-Commercial License (<http://creativecommons.org/licenses/by-nc/3.0/>), which permits unrestricted non-commercial use, distribution, and reproduction in any medium, provided the original work is properly cited.

Copyright © 2014 The Korean Association of Oral and Maxillofacial Surgeons. All rights reserved.

were thoroughly examined. Her skull, cranial nerves, eyes, ears, nose, sinuses, thyroid, and dentition were unremarkable. No cervical, axillary, epitrochlear, or inguinal adenopathy was detected. On oral and pharyngeal examination, severe tenderness was present on a bony prominence in the tonsillar cavity. Head and neck rotation was painful at the end of active range of motion. As a result, lateral skull and neck x-rays were taken that showed elongation of the styloid process, thereby confirming the diagnosis of Eagle syndrome.(Fig. 1) Laboratory studies and histopathology were not performed.

Upon diagnosis, treatment with pregabalin (75 mg/day) and amitriptyline (10 mg/day) was initiated. These medications improved the patient's cough and reduced the pain severity by about 50% within 2 months. Three and 6 months after

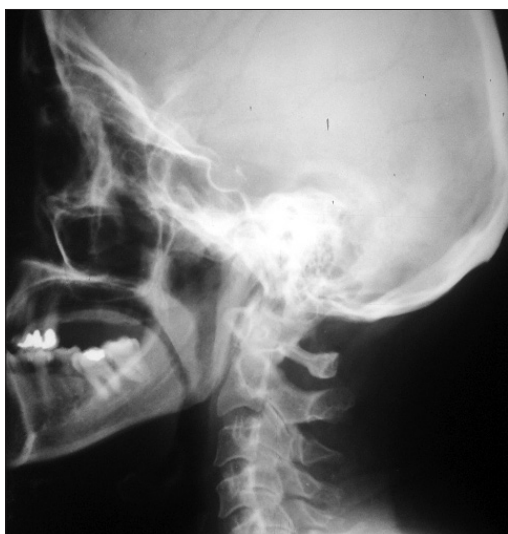

Fig. 1. A lateral skull and neck X-ray shows increased length of the styloid process.

Arman Taheri et al: Nonsurgical treatment of stylohyoid (Eagle) syndrome: a case report. *J Korean Assoc Oral Maxillofac Surg* 2014

treatment, her pain severity improved by about 80% and her NRS score decreased to one. The patient also experienced occasional pain-free intervals.(Table 1)

III. Discussion

In this study, Eagle syndrome was identified in our patient, after which medical therapy was initiated with an appropriate response.

Eagle syndrome may be unilateral or bilateral, although in most cases symptoms are unilateral. According to Moon et al.¹⁰, Eagle syndrome and elongation of the stylohyoid ligament is typically a bilateral process, though in our patient this condition was unilateral.

A calcified stylohyoid ligament is found in 4% to 28% of normal population¹¹. There is no direct correlation between the severity of Eagle syndrome and level of calcification¹². However, there is a clear relationship between longer lengths of the styloid process and higher pain intensity and severity of Eagle syndrome⁸.

Pharyngeal pain with radiation to the neck and ears poses a very difficult challenge for interpretation, including a vast number of differential diagnoses¹³⁻¹⁷.(Table 2) The differential diagnosis for Eagle syndrome includes inflammatory disorders, masses of the pharynx and tongue base, and cranial nerve neuralgia. On the other hand, patients with an elongated styloid process manifest some transient and non-specific symptoms as well as the severe classic symptoms, which require surgery¹⁸. Traumatic fracture of the apophysis, pharyngeal infection and inflammation, rheumatoid disorders of the hyoid bone, inflammation of the muscles attached to the styloid process, osteoarthritis of the cervical vertebrae, pressure on adjacent nerves such as cranial nerve IX and the

Table 1. Patient history, work-up, treatment, and outcomes

Work-up	Steps	Patient data
History	Age, gender, occupation Pain location Quality and severity Alleviating factors Aggravating factors Setting and radiation Past medical history Family history Medications	Fifty-three years, female, housewife Throat and left side of head and face Severe and penetrating pain with a maximum numeric rating scale of 4 Pressure on ear and diphenhydramine Certain smells and nervousness Coughing fits are associated with her pain attacks Hypertension and favism None Diphenhydramine and ibuprofen
Physical examination	Head, neck, eyes, ears, nose, throat	Severe tenderness on a bony prominence in the tonsillar cavity Pain with head and neck rotation at the end of active range of motion
Imaging	Lateral skull and neck X-ray	Elongation of the styloid process
Treatment	Medical treatment	Pregabalin and amitriptyline
Outcome		Pain improvement and numerical rating scale: 1

Arman Taheri et al: Nonsurgical treatment of stylohyoid (Eagle) syndrome: a case report. *J Korean Assoc Oral Maxillofac Surg* 2014

mandibular branch of the 5th cranial nerve and corda tympani, pathologies of the third molar, and pharyngeal scar following tonsillectomy are other pathologies that could mimic symptoms of Eagle syndrome. Different forms of pharyngeal neuralgia may also result in similar symptoms including laryngeal neuralgia, occipital neuralgia (involving Arnold's nerve), sphenopalatine neuralgia (secondary to sphenoidal inflammation), and finally trigeminal neuralgia which may account for sporadic pains with pressure within the auditory canal¹⁹. Disorders of the temporomandibular joint constitute another possible diagnosis. In our case, most other differential diagnoses were ruled out according to the history and physical examination findings.

Clinical diagnosis rests upon previous history of trauma or tonsillectomy and palpation of the tonsillar fossa. Radiologic studies such as an orthopantomograph or lateral skull view with the head slightly extended may help to confirm this diagnosis¹⁸. A precise history, examination, and imaging studies also contribute greatly to achieving the correct diagnosis. (Table 2) The final diagnosis in our case was confirmed by imaging.

Medical therapy is first-line treatment for Eagle syndrome.

Surgery with resection of the elongated styloid process is considered to be definitive treatment, however, surgery may be contraindicated in some cases or patients may decline operative intervention. In these cases, conservative treatment with oral medications may be considered. In cases that do not respond to medical therapies, surgery is indicated. Different medications may be used in medical management of Eagle syndrome based on the respective etiology, including analgesics, anticonvulsants, antidepressants, and local infiltration with steroids or long-acting local anesthetic agents²⁰. In our case, a tricyclic antidepressant (amitriptyline) and an anticonvulsant (pregabalin) were started after diagnosis. Our patient dramatically and persistently responded to conservative treatment after 3 and 6 months of therapy. Nonsurgical treatment of Eagle syndrome with gabapentin, tianeptine, tramadol, acetaminophen, local lidocaine injection and stellate ganglion block has also been reported²⁰. However, to our knowledge, our patient is the first case of Eagle syndrome to be treated with only oral medications, while previous similar cases also utilized a stellate ganglion block^{2,10,14-16,20}.

The exact mechanism by which medications achieve symptom relief in patients with Eagle syndrome is not known.

Table 2. Differential diagnoses for pain in the head, cervicofacial, and cervicopharyngeal regions

Etiology	Differential diagnosis
Vascular ¹³	Migraine, cluster headache, chronic tension and cervicogenic headaches, carotidynia, atypical facial pain, paroxysmal hemicranias; headaches of reactive vasodilation: fever, drug-induced, postictal, hyperthyroidism, hypoglycemia, hypoxia, hypercarbia; headaches associated with arterial hypertension: chronic severe hypertension, pheochromocytoma, coital headaches; headaches caused by cranial arteritis: temporal arteritis, etc.
Muscle spasm ^{13,14}	Headache of posturally-induced or perilesional muscle spasm: impaired posture, cervical spondylosis and other diseases of cervical spine; myofascial pain dysfunction syndrome (headache or facial pain associated with disorders of teeth, jaws, and related structures, or TMJ syndrome); headaches associated with psychophysiologic muscular contraction: muscle contraction headaches or tension-type headaches associated with disorder of pericranial muscles
Without demonstrable physical substrate	Headaches of uncertain etiology: tension headaches unassociated with disorder of pericranial muscles, some forms of posttraumatic headache; psychogenic headaches: hypochondriacal, conversional, delusional, and malingered; facial pain of uncertain etiology: atypical facial pain
Combined tension-migraine	Episodic migraine superimposed on chronic tension headaches, chronic daily headaches (associated with analgesic and/or ergotamine overuse, also called rebound headaches; not associated with drug overuse)
Meningeal inflammation	Subarachnoid hemorrhage, meningitis and meningoencephalitis, meningeal carcinomatosis
Altered intracranial pressure	Increased intracranial pressure: intracranial mass lesions (neoplasm, hematoma, abscess, etc.), hydrocephalus, benign intracranial hypertension, venous sinus thrombosis
Cranial neuralgias ^{15,16}	Decreased intracranial pressure: postlumbar puncture headaches, spontaneous hypotensive headaches Postherpetic neuralgia, glossopharyngeal, trigeminal, superior laryngeal, occipital, pterygopalatine ganglion, intermediate nerve, geniculate neuralgia
Bones and joints ^{13,14}	Clicking jaw, unerupted or distorted third molar, faulty dental prostheses, salivary gland disease, degenerative disc disease, diffuse idiopathic skeletal hyperostosis, rheumatoid arthritis, spondyloarthropathies, juvenile rheumatoid arthritis, osteomyelitis, infectious discitis, stylohyoid (Eagle) syndrome
Ear, nose, and throat diseases	Chronic tonsillitis, tonsillar calculi, spasm of the pharyngeal constrictor muscle, otitis, mastoiditis, fracture of the hyoid bone, pterygoidhamulus bursitis
Other diseases ¹⁷	Chronic laryngopharyngeal reflux, psychosomatic diseases, foreign bodies, inflammatory and neoplastic processes in the oropharyngeal area, pharyngeal and base of tongue tumors, nuchal cellulitis and fibrositis, neck-tongue syndrome
Referred pain	TMJ pain, cardiac pain, diaphragmatic irritation, gastrointestinal sources (peptic ulcer disease, gallbladder, pancreas)

(TMJ: temporomandibular joint)

Arman Taheri et al: Nonsurgical treatment of stylohyoid (Eagle) syndrome: a case report. J Korean Assoc Oral Maxillofac Surg 2014

The cause of pain in Eagle syndrome is the stimulation of adjacent nerves by the elongated styloid process and secondary induced inflammation. It seems that medications such as anticonvulsants and antidepressants may reduce nerve stimulation and consequently pain intensity by altering the concentration of neurotransmitters, and analgesics such as nonsteroidal antiinflammatory drugs may improve pain by reducing inflammation in adjacent tissues.

In conclusion, lateral skull imaging in cases suspicious for Eagle syndrome is recommended to confirm this diagnosis, and medical therapy should be considered as first-line treatment for this rare condition.

Conflict of Interest

No potential conflict of interest relevant to this article was reported.

Acknowledgements

The authors would like to thank the Farzan Institute for Research and Technology for technical assistance.

References

- Balbuena L Jr, Hayes D, Ramirez SG, Johnson R. Eagle's syndrome (elongated styloid process). *South Med J* 1997;90:331-4.
- Eagle WW. Elongated styloid processes: report of two cases. *Arch Otolaryngol* 1937;25:584-7.
- Murtagh RD, Caracciolo JT, Fernandez G. CT findings associated with Eagle syndrome. *AJNR Am J Neuroradiol* 2001;22:1401-2.
- Soldati AB, Miguelote C, Quero C, Pereira R, Santos R, Soares C. Eagle's syndrome. *Arq Neuropsiquiatr* 2013;71:265-6.
- More CB, Asrani MK. Evaluation of the styloid process on digital panoramic radiographs. *Indian J Radiol Imaging* 2010;20:261-5.
- Phulambrikar T, Rajeshwari A, Rao BB, Warhekar A, Reddy P. Incidence of elongated styloid process: a radiographic study. *J Indian Acad Oral Med Radiol* 2011;23:S344-6.
- Bagga MB, Kumar CA, Yeluri G. Clinicoradiologic evaluation of styloid process calcification. *Imaging Sci Dent* 2012;42:155-61.
- de Andrade KM, Rodrigues CA, Watanabe PC, Mazzetto MO. Styloid process elongation and calcification in subjects with tmd: clinical and radiographic aspects. *Braz Dent J* 2012;23:443-50.
- Ilgüy M, Ilgüy D, Güler N, Bayirli G. Incidence of the type and calcification patterns in patients with elongated styloid process. *J Int Med Res* 2005;33:96-102.
- Moon CS, Lee BS, Kwon YD, Choi BJ, Lee JW, Lee HW, et al. Eagle's syndrome: a case report. *J Korean Assoc Oral Maxillofac Surg* 2014;40:43-7.
- Gorlin RJ, Cohen MM, Levin LS. *Syndromes of the head and neck*. New York: Oxford University Press; 1990.
- Goaz PW, White SC. *Oral radiology: principles and interpretation*. St. Louis, Missouri: Mosby; 1994.
- Casale M, Rinaldi V, Quattrocchi C, Bressi F, Vincenzi B, Santini D, et al. Atypical chronic head and neck pain: don't forget Eagle's syndrome. *Eur Rev Med Pharmacol Sci* 2008;12:131-3.
- Gelabert-González M, García-Allut A. Eagle syndrome. An unusual cause of neck pain. *Neurocirugia (Astur)* 2008;19:254-6.
- Chi J, Harkness M. Elongated stylohyoid process: a report of three cases. *N Z Dent J* 1999;95:11-3.
- Nishihara K, Hanakita J, Kinuta Y, Kondo A, Yamamoto Y, Kishimoto S. Three cases of Eagle's syndrome. *No Shinkei Geka* 1986;14(3 Suppl):441-5.
- Eversole LR. *Clinical outline of oral pathology: diagnosis and treatment*. 2nd ed. Philadelphia: Lea and Febiger; 1978.
- Prasad KC, Kamath MP, Reddy KJ, Raju K, Agarwal S. Elongated styloid process (Eagle's syndrome): a clinical study. *J Oral Maxillofac Surg* 2002;60:171-5.
- Mortellaro C, Biancucci P, Picciolo G, Vercellino V. Eagle's syndrome: importance of a corrected diagnosis and adequate surgical treatment. *J Craniofac Surg* 2002;13:755-8.
- Han MK, Kim DW, Yang JY. Non surgical treatment of Eagle's syndrome: a case report. *Korean J Pain* 2013;26:169-72.